

Epilepsy and Isolated Hemimegalencephaly

Epilepsi ve İzole Hemimegalensefali

Cengiz Kaplan Bursa Military Hospital, Department of Neurology, Bursa, Turkey

Twenty-one year old male patient receiving epilepsy treatment presented at our center for follow-up and check-up. He had been receiving treatment for complex partial seizures since he was eight years old. He had been using valproic acid 1500 mg/day and carbamazepine 1200 mg/day for the last four years and his seizures had been under control for the past two years. His neurological examination was normal except for slight mental retardation. Among the EEG examinations performed under treatment, four were normal, while two were abnormal and showed mild slowing of basic activity on the left hemisphere. Cranial MRI was performed with suspected symptomatic epilepsy four times in 2 separate centers, and 3 of these were assessed as normal. The third MRI timewise, was reported to

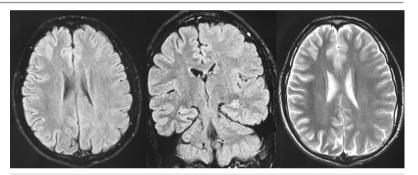

Figure 1. The volume of the left cerebral hemisphere is increased asymetrically compared to the right hemisphere. T2 and FLAIR images show increase in left hemisphere white matter intensity.

show left hemimegalencephaly (HME) (Figure 1). When other examinations were retrospectively evaluated the pathology was found in all. HME is a rare anomaly characterized with the overall or partial hamartomatous proliferation of a hemisphere. It is seen at a rate of 1-3 in 1000 in children with epilepsy. There are 3 distinct clinical forms and the most common is the isolated form. The second form includes systemic manifestations such as hemigigantism and neurocutaneous syndromes. Brain stem as well as cerebrum and cerebellum involvement may be seen in the third form (1). Although it is fairly simple to recognize HME with MRI, isolated forms ocasionally present a problem and be missed. The clinician and the radiologist may help diagnosis by sharing information.

Key Words: Epilepsy, hemimegalencephaly **Anahtar Kelimeler:** Epilepsi, hemimegalensefali

Reference

1. Yapıcı Z, Gürses C. Serebral kortikal gelişimsel anomaliler ve epilepsi. In: Bora İ, Yeni SN, Gürses C (eds). Epilepsi. 1rd ed. İstanbul: Nobel Tıp Kitabevleri, 2008:411-443.